

# Hemophagocytic Lymphohistiocytosis Syndrome in a Crohn's Patient with Subacute EBV Infection

Hospital Medical Center
Graduate Medical Education

Jaskiran Mann DO, M Hanewich DO, E Van DO, S Guda DO, M Mckenzie MD FACP, S Silver FACOI, P Stewart MD

Valley Hospital Medical Center - Las Vegas, NV

## INTRODUCTION

- Hemophagocytic lymphohistiocytosis (HLH) syndrome is a rare, life-threatening hyperinflammatory condition of pathologic immune activation involving impaired cytotoxic T and NK cell function.<sup>1,2</sup>
- Here we outline a case of Hemophagocytic lymphohistiocytosis syndrome in the setting of Crohn's disease and subacute Epstein Barr Virus (EBV) infection.

# BACKGROUND

• In HLH syndrome, cytotoxic T and NK cells' ability to eliminate activated macrophages is impaired, leading to excessive cytokine secretion with resultant tissue damage and multi-organ failure. <sup>1,2</sup>

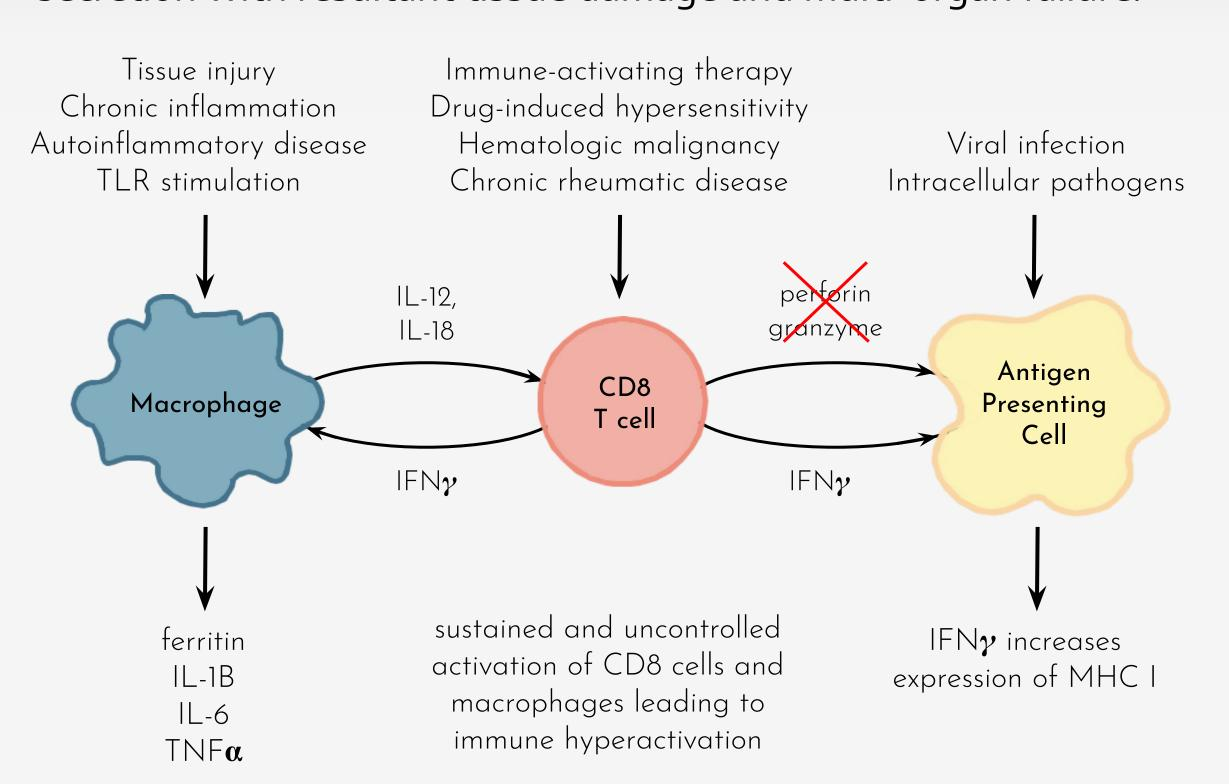

- Impaired cell function can be due to genetic or environmental causes, or specific underlying disease states, including infection, malignancy, rheumatologic disorders, and primary immunodeficiencies.<sup>3,4</sup>
- In young adults, HLH is most commonly associated with infection.<sup>7</sup>
- Patients can present with a febrile illness with multiple organ involvement. A few cases have reported gastrointestinal symptoms.<sup>5</sup>
- Early in the disease course, some patients may not meet the strict diagnostic criteria for HLH, thus representing potentially preventable delays in diagnosis and treatment.<sup>8</sup>

#### Table 1

## Diagnostic Criteria for Hemophagocytic Lymphohistiocytosis

- Five of the following eight findings:
- Fever ≥ 38.5°C
- Splenomegaly
- Peripheral blood cytopenia, with ≥ 2 of the following:
- hemoglobin < 9 g/dL</li>
- platelets < 100,000/uL</li>
- absolute neutrophil count < 1000/ul</li>
- Hypertriglyceridemia (fasting > 265 mg/dL) and/or hypofibrinogenemia (fibrinogen < 150 mg/dL)</li>
- Hemophagocytosis in bone marrow, spleen, lymph node, or liver
- Low or absent NK cell activity
- Ferritin > 500 ng/mL
- Elevated soluble CD25 (alpha chain of the soluble IL-2 receptor) > 2400 U/mL

### INITIAL PRESENTATION

- **HPI** 22 year old male with Crohn's disease on Vedolizumab presents for nausea, vomiting, and left-sided abdominal pain that began 10 days prior. He visited an emergency department 5 days earlier for similar symptoms and was discharged home with prednisone for likely Crohn's flare. Patient returned to the ED because symptoms failed to improve. History reveals sore throat 1 month prior, negative for strep throat.
- Vital Signs T 101.3°F, HR 29, RR 17, BP 101/63, 97% on room air.
- **Physical Exam** Alert and oriented. Mucous membranes moist. Abdomen soft, diffusely tender to palpation without guarding, rigidity, or rebound tenderness. No hepatosplenomegaly. Bowel sounds normoactive. Palpation of neck and groin reveals no swelling or tenderness of groin nodes.

Labs

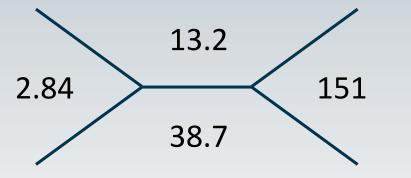

 141
 109
 10

 4.0
 28
 0.88

CRP 1.00 actic acid 1.9 AST 22 ALT 21 Alk Phos 59 TBili 0.5

Imaging CT abdomen/pelvis with contrast: wall thickening in transverse, descending, and sigmoid colon.

# HOSPITAL COURSE

- **Hospital day 1** Patient started on Methylprednisolone for acute Crohn's flare Consulted Gastroenterology; colonoscopy showed colitis with moderate disease activity.
- Hospital day 2 Patient became febrile.
   Labs: downtrending leukopenia and thrombocytopenia, microcytic anemia, and uptrending CRP.
   Consulted Infectious Diseases; extensive infectious and autoimmune workup initiated.
   Patient was started empirically on Vancomycin and Cefepime given high suspicion for infectious etiology.
- Hospital day 3 Oncology consulted for worsening leukopenia and thrombocytopenia, CD4 count 204.

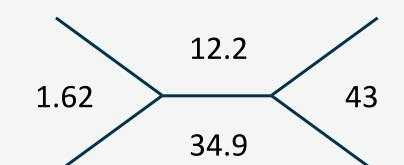

 135
 106
 11

 9

 4.1
 23
 0.81

CRP 13.20
lactic acid 2.4
ferritin > 40,000
transferrin 36

AST 496 ALT 241 Alk Phos 116 TBili 1.1

Abdominal ultrasound and acute hepatitis panel to evaluate for transaminitis were unremarkable.

- **Hospital day 9** EBV IgM resulted positive, but no heterophile antibodies detected. HIV negative. CBC with manual diff showed uptrending reactive lymphocytes.
- CT abd/pelvis: markedly increased spleen length; unilateral hilar adenopathy, likely reactive lymph node.

  Hospital day 10 CT-guided bone marrow biopsy revealed active megakaryopoiesis and histiocytes with
- **Hospital day 10** CT-guided bone marrow biopsy revealed active megakaryopoiesis and histiocytes with hemophagocytosis. Lab findings include:

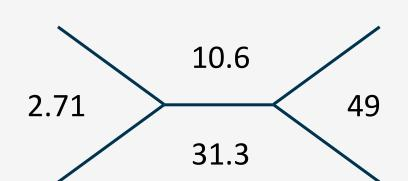

 137
 108
 8

 3.6
 25
 0.55

ferritin 24,214 fibrinogen 118 ANC 890 CD4 39 AST 661 ALT 531 Alk Phos 485 TBili 7.5

• Patient was transferred to a tertiary care center for chemotherapy induction and adjuvant therapy with Rituximab and Acyclovir for underlying EBV infection.

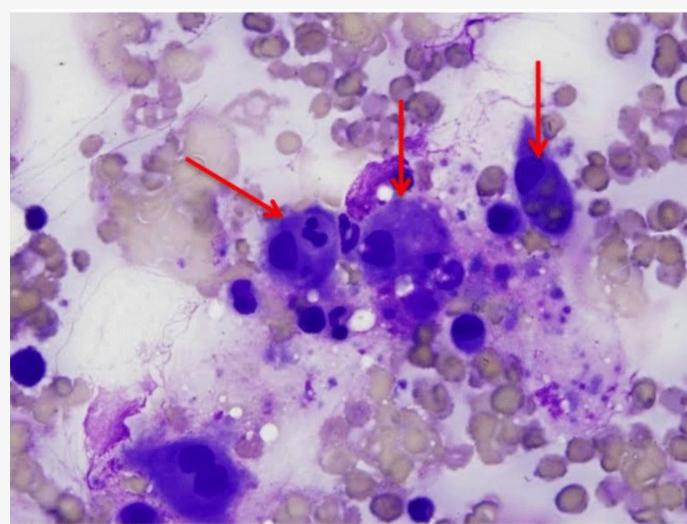

Figure 1
Wright stained bone
marrow aspirate smear
showing macrophages
(histiocytes) containing
ingested cells, namely
erythrocytes (2 left
arrows).9

Figure 2
Patient's CT abdomen/
pelvis showing marked
splenomegaly, greater
than 16cm.

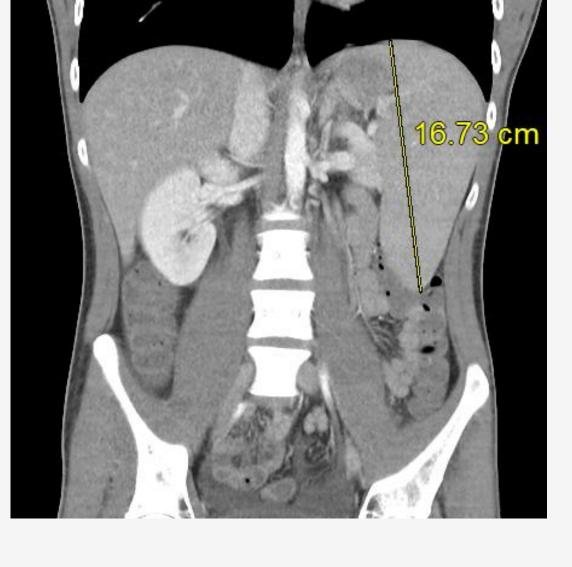

#### DISCUSSION

- The etiology of the patient's rapidly increasing transaminitis was initially unclear, as it was significantly more elevated than could be attributed to Vedolizumab-induced hepatotoxicity. The pattern of transaminitis followed by hyperbilirubinemia appears to be consistent with ischemic hepatopathy, likely related to sepsis; it is also consistent with EBV-associated HLH.<sup>3</sup>
- Distinguishing between a primary EBV infection, such as infectious mononucleosis, and EBV-associated HLH is necessary to guide treatment. In contrast to a primary EBV infection, EBV complicated by HLH presents significantly more toxic-appearing and is associated with persistent life-threatening bicytopenias, more severe and persistent hepatitis and coagulopathy, and worsening splenomegaly.
- HLH was considered in the differential diagnosis after anemia workup revealed significantly elevated ferritin with less than 45% transferrin saturation. Ferritin > 10,000 alone is 90 percent sensitive and 96 percent specific for the diagnosis of HLH.<sup>7</sup>
- While there have been case reports of EBV-associated HLH in patients with Crohn's disease, IBD is not commonly associated with HLH. The patient's history of Crohn's disease and chronic immunosuppression may have made the patient more susceptible to contracting and developing a primary EBV infection as well as the subsequent immune system derangement.
- Treatment of EBV-associated HLH requires addressing the underlying cause as well as the HLH. The patient was treated with adjuvant Rituximab and, later, Acyclovir to reduce the EBV viral load, which studies have shown to correlate with overall survival. <sup>3,4,5</sup>

## CONCLUSION

- Due to its variable clinical presentation, association with other conditions, and low incidence, HLH is often underdiagnosed.<sup>3,4</sup>
- The prognosis for HLH is significantly improved with prompt diagnosis and treatment, 1,3 especially for patients with EBV-associated HLH, given a 1 year mortality rate of 78%. 4,7
- Maintaining clinical suspicion for HLH in patients not traditionally identified as high risk for HLH, such as those with IBD, is critical.

#### REFERENCES

- 1. Hoffman R, Benz EJ, Silberstein LE, et al. *Hematology: Basic Principles and Practice*. Philadelphia, PA, PA: Elsevier; 2018.
- 2. Zhang P, Zeng C, Cheng J, et al. Determination of Epstein-Barr Virus-Infected Lymphocyte Cell Types in Peripheral Blood Mononuclear Cells as a Valuable Diagnostic Tool in Hematological Diseases. Open Forum Infect Dis. 2019;6(5):ofz171. Published 2019 Apr 4. doi:10.1093/ofid/ofz171
- 3. Marsh RA. Epstein-Barr Virus and Hemophagocytic Lymphohistiocytosis. Front Immunol. 2018;8:1902. Published 2018 Jan 8. doi:10.3389/fimmu.2017.01902
- 4. Lai W, Wang Y, Wang J, Wu L, Jin Z, Wang Z. Epstein-Barr virus-associated hemophagocytic lymphohistiocytosis in adults and adolescents-a life-threatening disease: analysis of 133 cases from a single center. Hematology. 2018;23(10):810-816. doi:10.1080/10245332.2018.1491093
- 5. Bahabri S, Al Rikabi AC, Alshammari AO, Alturkestany SI. Hemophagocytic lymphohistiocytosis associated with Epstein-Barr virus infection: case report and literature review. J Surg Case Rep. 2019;2019(6):rjy096. Published 2019 Jun 28. doi:10.1093/jscr/rjy096
- 6. Virdis F, Tacci S, Messina F, Varcada M. Hemophagocytic lymphohistiocytosis caused by primary Epstein-Barr virus in patient with Crohn's disease. World J Gastrointest Surg. 2013;5(11):306-308. doi:10.4240/wjgs.v5.i11.306
   7. Tong QJ, Godbole MM, Biniwale N, Jamshed S. An Elusive Diagnosis: Case Reports of Secondary Hemophagocytic Lymphohistiocytosis and
- Review of Current Literature. Cureus. 2019;11(4):e4548. Published 2019 Apr 26. doi:10.7759/cureus.4548

  8. Risma KA, Marsh RA. Hemophagocytic Lymphohistiocytosis: Clinical Presentations and Diagnosis. J Allergy Clin Immunol Pract.
- 2019;7(3):824-832. doi:10.1016/j.jaip.2018.11.050
  9. S, R., C, L., ST, M., Moser K2, B. and N, P. A Unique Case Of Epstein Barr Virus Related hemophagocytic Lymphohistiocytosis With Very Complex cytogenetics In An Adult Male. Ann Hematol Oncol. 2016; 3(8): 1109.